J. Egypt. Soc. Parasitol. (JESP), 53(1), 2023: 63 – 70

Online: 2090-2549

# EFFECT OF KALOBIN (PELARGONIUM REINFORME/SIDOIDES EXTRACT) ON MURINE INTESTINAL *TRICHINELLA SPIRALIS*

Ву

# NAGAT AHMED SOLIMAN<sup>1</sup>, ASMÁA ABDELMONIEM EL-KHOLY<sup>1</sup>, LINA ABDEL-HADY MOHAMED<sup>2</sup> AND DINA ABD EL-HADY MOHAMED<sup>1</sup>

<sup>1</sup>Departments of Medical Parasitology and <sup>2</sup>Medical Biochemistry and Molecular Biology, Benha Faculty of Medicine, Benha University, Egypt (\*Correspondence:drnagatahmed@yahoo.com)

### Abstract

Trichinellosis is a worldwide risky zoonotic nematode infecting people particularly in pig raising countries. The present study evaluated management of *Trichenella spiralis* infection with Kalobin<sup>®</sup>, a widely used herbal remedy for respiratory infections as compared to Albendazole<sup>®</sup>.

Consequently, one hundred Swiss albino male mice were divided in five groups of 20 each. GI: untreated, uninfected mice (negative control). GII: infected untreated mice (positive control). GIII: infected treated with Albendazole (ABZ) started three days after infection and continued for three successive days. GIV: infected and treated with Kalobin began 24 hours after infection and went on for 6 consecutive days since infection. GV: infected mice and Kalobin treated started 15 day before infection up to 6 successive days (pretreated group). Two hundred *T. spiralis* larvae were given orally to all groups except GI and evaluated parasitological, histopathological, and biochemical of the efficacy of treatment.

The results showed that both GIII and GV caused substantial decrease in intestinal adults' count than other ones (94.4%, & 52.1% respectively). These results were supported by the enhancement of histology and biochemistry findings.

Keywords: Trichinellosis, Mice, Kalobin, Albendazole, GSH, IL-4, IL-10, MDA.

## Introduction

*Trchinella spiralis* annually infected about 11 million people worldwide through consumption of raw or undercooked flesh of diseased livestock (Rózycki *et al*, 2022). In general, not less than 55 countries have reported zoonotic trichinosis (CDC, 2016).

In the Mediterranean and African regions, human trichinellosis was rare, and stems mostly from the religious practices and food habits but, sylvatic one was reported (Pozio, 1991). In Egypt, trichinosis was reported in man and animals (Morsy *et al*, 2022). Dyab *et al.* (2019) reported that prevalence of *T. spiralis* larvae in slaughtered pigs; from Governmental Basatin Slaughterhouse were 2/ 184 (1.08%). Mohammed *et al.* (2022) concluded that to have effective preventive and control measures for trichinosis pigs must not feed on garbage and preventing pigs slaughtering outside the slaughterhouses

Tissue damage in trichinellosis is a result of numerous variables in addition to the direct harm brought on by the parasite itself. The increased production of different stress markers, such as superoxide dismutase and malondialdehyde (MDA), indicates that the oxidative stress condition that comes along with Trichinella infection is one of the primary sources of this harm (Mido et al, 2012). Also, recruitment of inflammatory cells that, when activated, release an overabundance of nitrogen species, the reactive oxygen species (ROS) and the other free radicals (Chiumiento and Bruschi, 2009). T-helper cells are needed for immunological reaction against T. spiralis in the intestinal phase, Th1 and Th2 cells were stimulated during this process, with Th1 type initially predominating to achieve protection and parasite elimination (Ilic et al, 2021). IL-4, IL-5, IL-10, & IL-13 cytokines and IgE were secreted during this process (Bruschi and Chiumiento, 2012). Thus, IL4 and IL13 resulted in production of tumor necrosis factor (TNF) and interferon (INF- $\gamma$ ) to localize inflammation (Akiho et al, 2011). Nitric oxide is produced as a consequence of TNF release stimulating iNOS enzyme (NO). T. spiralis enteropathy is accelerated by inflammatory reaction

established by TNF- $\alpha$  and NO (Wink *et al*, 2010). Anti-inflammatory and antioxidants medications aid in the protection of humans (Kazemzadeh *et al*, 2014). However, widely used non-steroidal or steroidal medications have side effects restricted their use (Oray *et al*, 2016).

Thus, anti-parasitic therapies of plant or herbal extracts were tried. Myrrh and thyme mixtures were tested experimentally murine T. spiralis (Attia et al. 2015). Spinosa leaf extract showed anti-trichinellosis efficiency (Yadav and Temjenmongla, 2012). The immunostimulant and effective remedy for respiratory infections Kalobin is a natural extract of Pelargonium reniforme/sidoides stems (Chuchalin et al, 2005). P. reniforme/sidoides contained significant quantities of calcium, silica, Gallic acid, Gallic acid methyl ester, and tri- and tetra-oxygenated cumarine, among other useful substances (Alossaimi et al, 2022). Infections of the sinus, pharynx, respiratory system and tonsillo-pharyngitis and bronchitis were successfully treated with polyphenols compounds such as cumarin (Kayser et al, 2001). Besides, Gallic acid was impacted through the activation of the macrophage functions for generation of TNF $\alpha$ , iON, and IFN- $\gamma$ , converting it as an anti-leishmanial therapy (Kolodziej et al, 2003).

The study aimed to evaluate the efficacy of Kalobin<sup>®</sup> in treatment of the experimental infected mice with albendazole<sup>®</sup> as a standard anthelminthic drug.

#### Materials and Methods

Clean laboratory bred male Swiss Albino mice about  $25 \sim 30g$  and 6 to 8 weeks old were purchased from Theodor Bilharz Research Institute (TBRI). By repeated passage, *T. spiralis* strain was maintained given as about 200 larvae orally to each mouse.

Drugs:1- Albendazole<sup>®</sup>: Alzental suspension (EIPICO), a commercially available drug preparation was used in a dose of 20 mg/ ml. 2- Kalobin<sup>®</sup>: A natural extract of *Pelargonium reniforme/sidoides* roots was purchased as an oral drops in a dose of 200µg/dl (Marcyrl Pharmaceutical Industries, El Obour City, Egypt).

Experimental design: A total of 100 Albino mice were classified into five groups of 20 mice each. GI: Neither infected nor treated mice (negative control). GII: Infected, but untreated mice (positive control). GIII: Infected and Albendazole treated on the third post-infection day as 50mg/kg/day by an intra-esophageal gavage for three days (Li et al, 2012). GIV: Infected and Kalobin treated with dose of 200µg/dl started 24hr post-infeection (P.I.) and continued for 6 successive days in a dose of 200µg/dl (Amer et al, 2006). GV: Infected mice and immune-stimulated with Kalobin at a dose of 200µg/dl started 15<sup>th</sup> day before infection and continued for 6 successive days (pretreated group).

Ethical clearance: The experimental mice were kept in an appropriate animal house. The study was approved by the Scientific Research Ethical Committee Faculty of Medicine (RC: 26-10-2022), which went with the Helsinki's Declarations (2008).

Histopathological study: Ten mice from every group were sacrificed on the 7<sup>th</sup> day PI and 1 ml intestinal samples were dissected out. Fixed samples were processed for paraffin sectioning (5 $\mu$ m) and hematoxylin and eosin (H & E) staining for histopathologically examinations (Fischer *et al*, 2008).

Counting adult worms in the small intestine required cutting the remaining parts of each group into 2cm to be soaked in physiological saline at 37°C for 3 to 4 hours. Then the intestine was completely shaken in liquid and saline rinsed, the solution was centrifuged at 1500 rpm for five minutes and microscopically examined for the adults' counting in the sediment of each group (Wakelin and Lioyed, 1976)

For biochemical assays: The intestines of each group were dissected, rinsed in an icesaline, sliced into numerous tiny fragments, weighed, homogenized in normal buffer phosphate solution before being centrifugation at 12,000g for 20 min at 4°C. The supernatant was subsequently maintained at 80°C until needed (Lowry et al, 1951).

For the evaluation of oxidant/anti-oxidant state in intestinal tissue homogenates, Biodiagnostic's commercial assays were used to measure the levels of MDA and reduced glutathione (GSH), both IL-4 and IL-10 were measured by ELISA (Ray-Biotech Inc., Peachtree Corners, Georgia, USA, and Chongqing Biospes Co., Chongqing, China, respectively), after the manufacturer's protocols and results were read on a micro-plate reader at 450nm with a correction wavelength marked at 570nm (Stat Fax<sup>®</sup>2100, Fisher Bioblock Scientific, Strasbourg, France)

Statistical analysis: Data were collected, tabulated, computerized and analysed by the software SPSS (Statistical package for social science) version 25. Data were expressed as mean and standard deviation  $\pm$ SD. Significant difference was evaluated by ANOVA and/or Kruskal-Wallis as indicated. P value <0.05 was considered significant.

#### Results

Histologically: By comparing GIII and GV to positive control, small intestine sections demonstrate a substantial reduction in level of inflammation and restored villi architecture. Specifically in lamina propria and core of the villi, GII demonstrated a dense inflammatory cellular infiltrate along with shortening, flatness, and proliferation of goblet cells. Also, core of the villi in the Kalobintreated mice exhibited moderate inflammation.

Total *T. spiralis* adult count (TAC) in intestinal contents: TAC was performed on 7<sup>th</sup> day PI for all groups. A significant difference was between positive and negative controls. The mean TAC in GII (positive control) was 77.10 $\pm$ 8.86. The TAC was significantly decreased in GIII (ABZ treated) compared with GII, which reached 4.40 $\pm$ 2.22. There was insignificant decrease in TAC in GIV (Kalobin treated) compared with GII. As to the GV (Kalobin pretreated), there was significant decrease in the TAC in GV as compared with GII. As compared to the positive control, there was marked reduction in intestinal of adult worms' counts in all the treated groups.

Reduction rates in the intestinal phase were 94.4% in albendazole treated mice, 52.1% in pretreated Kalobin and 38.6% in Kalobin treated mice.

As to IL-4 concentrations positive and negative controls showed significant differences from one another. Levels of IL-4 in GII were 64.49±11.75. There was high significant decrease in GIII (ABZ treated) compared with GII. But, there was insignificant decrease in GIV compared with GII. But, comparing GII to GV showed a substantial decline. IL-10 levels in intestinal homogenates; there was a substantial disparity between the positive and negative controls.

In GII (positive control) the levels were  $145.8\pm16.37$ . There was significant decrease in GIII (ABZ treated) compared with GII. Also, there was no significant decrease in GIV (Kalobin treated) compared with GII. The GV (Kalobin pretreated), there was significant decrease in GV compared with GII.

MDA levels in the intestinal homogenates were compared among all groups. The negative and positive controls didn't show significant differences  $(1.45\pm0.28 \& 3.21\pm0.42)$ . There was a significant decrease in GIII compared with GII. There was insignificant de crease in GIV (infected Kalobin treated) compared with GII. GV showed significant decrease compared to GII.

Reduced glutathione in intestinal homogenates: Levels of reduced glutathione in positive and negative control showed a significant difference between one another. The levels of the reduced glutathione in GII were 1.21±0.11. There was a significant increase in GIII and insignificant increase in GIV as compared with GII. As to GV, there was significant inGV compared with GII.

Details were shown in tables (1 & 2) and figures (1, 2, 3, 4 & 5)

Table 1. Comparison of 1. spiritus addit count in mestine among groups.							
Groups	T. spiralis adult count in intestine	Reduction %	P-value				
GI	$0.0\pm0.0$	-	-				
G II	77.10±8.86	-	-				
GIII	4.40±2.22	94.4%	-				
G IV	46.10±15.50	38.6%	0.010				
GV	36.40±14.86	52.1%	0.048				

Table 1: Comparison of *T. spiralis* adult count in intestine among groups.

Table 2: Levels of IL 4, IL 10, MDA and reduced glutathione among groups								
Variations	GI	GII	GIII	GIV	GV	P value		
IL 4	29.49 ±3.93	64.49±11.75	40.08±7.38	52.75±9.09	49.44±11.76	p1<0.001		
(pg/mL tissue)						p2= 0.001		
						p3= 0.182		
						p4= 0.047		
IL 10	$62.23 \pm 15.15$	$145.81 \pm 16.37$	95.06±18.14	123.85±22.32	115.08±23.46	p1<0.001		
(pg/mL tissue)						p2<0.001		
						p3= 0.123		
						p4= 0.027		
MDA	1.45±0.28	3.21±0.42	2.35±0.64	2.89±0.28	2.52±0.32	p1<0.001		
(nmol/gm tissue)						p2<0.001		
						p3= 0.429		
						p4= 0.005		
Reduced glutathione	$5.09 \pm 0.04$	1.21±0.11	$4.10 \pm 0.33$	$2.39{\pm}~0.27$	$3.20 \pm 0.36$	p1<0.001		
(mg/ tissue)						p2<0.001		
						p3= 0.109		
						p4= 0.003		

 $P \le 0.05 =$ significant,

P≤0.05 significant, P1: between GsII & I, p2: between GsII & III, P3: between GsII & IV, P4: between Gs II & V

#### Discussion

Albendazole therapy has been associated with transient and asymptomatic elevations in serum aminotransferase levels in up to 50% of patients treated for more than a few weeks. These abnormalities rapidly improve with stopping therapy which is rarely required (~4%). Albendazole has also been associated with rare instances of clinically apparent liver injury. The onset of injury has been within a few days to as long as 2 months of starting therapy or more rapidly with multiple courses of treatment (Ben Fredj *et al*, 2014).

In the present study, regarding the antiparasitic impact showed a substantial drop in TAC in the infected mice and immunestimulated with Kalobin (52.1%) compared to positive control. In agreement with the recorded observation, mice treated with herbal extract Alchinal, a complicated mixture made up of three ingredients (Echinacea purpura extract, *Allium sativum* extract and coca) harbored significantly fewer *T. spiralis* larvae (Bany *et al*, 2003). At this point in research, the exact process by which kalobin produces its anti-helminthic effect is & III, P3: between GsII & IV, P4: between Gs II & V unknown. However, it is thought that plant extracts may exert their effects through activation of antigen presenting cells as well as antibody production ((Amer *et al*, 2006).

In the present study, the histopathological examination of small intestines in infected mice and Albendazole treated and infected mice with Kalobin immune-stimulated showed significantly less inflammation than both the positive control group and Kalobintreated group, as well as restored villi architecture. This agreed with Amer et al. (2006) in Egypt they proved the immune-stimulating effect of Pelargonium reinforme/sidoides extract (Kalobin®) against Prohemistomum vivax Also, this agreed with Abdel Menaem et al. (2022) in Egypt who reported that Kalobin's immuno-potentiating effects on the treatment of schistosomiasis mansoni in vivo whether used alone or in conjunction with praziquantel. Gallic acid, the primary component of Pelargonium extract, was demonstrated by Kayser et al. (2001) to have an anti-leishmanial good effect. They noted that therapy with pelargonium extract resulted in the generation of TNF-ά, iNO, and INF-, which activated the macrophages.

Also, Tomex (garlic), according to Abou Hussien *et al.* (2022), has a potential in vitro antiparasitic action and may be an efficient alternate drug for *T. spiralis* adult worms and muscle larvae because it is a cost-effective, easily-accessible without the unpleasant smell of natural garlic plant. In the same time, *Nigella sativa* (black seeds), Ivermectin<sup>®</sup>, and Albendazole<sup>®</sup> were evaluated by Nada *et al.* (2018) for their ability to effectively treating mice infected with the different phases of *Trichinella spiralis*.

In the present study, IL-4 and IL-10 cytokines expressions were significantly down-regulated in GV compared to GII. But, between both GIII and GV, there was barely a change. By decreasing intestinal mastocytosis, which significantly contributed to villi injury and atrophy during T. spiralis infection, reduced IL-4 production may be beneficial in trichinellosis (Serna et al, 2006). More or less similar results were reported by Marshman et al. (2002); Sofronic-Milosavlijevic et al. (2013); Chen et al. (2013) and Ding et al. (2017), they showed that IL-4 mRNA is elevated in T. spiralis infected animals compared to uninfected ones. Goblet cell hypertrophy has been demonstrated to require the Th2 cytokines, particularly IL-4, which is a crucial aspect of intestinal nematode infection (Kuperman et al, 2005). According to Ding et al. (2017) TGF production, IL-4, IL-10, raised by more than three times when compared to the control ones. Additionally, while the production of IL-4 and IL-10 increased throughout the whole intestinal phase, IL-2 was down-regulated in early phases of infection. T. spiralis provided DCs with immunomodulatory capabilities and made them favor a Th2-polarized response (Stolley and Campbell, 2016). Free radicals and ROS are produced in large amounts during T. spiralis infection by both the parasite and the host as a result of inherent and learned immune reactions (Bruschi et al, 2003; Othman et al, 2016). The antioxidants are crucial to metabolism and aid in defending the host against oxidant-mediated

negative impacts (Bruschi and Chiumiento, 2011). The positive control's small intestine had significantly higher levels of the oxidative stress indicators than the negative control group did. This agreed with many authors (Wojtkowiak-Giera et al, 2012; Blum et al, 2013; Kazemzadeh et al, 2014). The decline in MDA levels and the rise in GSH levels indicate that oxidative stress was reduced in GIII, GIV, & GV. Besides, the present data agreed with Hamed et al. (2022) who reported that curcumin's anti-inflammatory, antioxidant, and anti-angiogenic properties helped to alleviate trichinellosis and curcumin has potential as an adjunctive other antiparasitic drugs (Gabrashanska et al, 2019). Moreover, trichinellosis was successfully easily treated with antioxidant-agents like selenium and resveratrol (Elgendy et al, 2020).

#### Conclusion

The outcome results demonstrated how Kalobin orally protected against the pathological impacts of *T. spiralis* infection. This was significantly added by the anti-inflammatory and antioxidant effects of Kalobin. Meanwhile, albendazole (Albenza) or even mebendazole (Emverm) can kill *Trichinella* adults and larvae in the small intestine. But, they particularly albendazole may cause nausea, vomiting, stomach pain and diarrhea during the treatment.

Lastly, infection control in farming pigs and pig-products is a must for human safety.

#### References

Abdel Menaem, HN, Moustafa1, MA, Sarhan, RM, William, SA, Abdel-Rahman, AA, 2022: Experimental *in vivo* assessment of immunomodulatory effect of Kalobin (*Pelargonium reinforme/sidoides* extract) on schistosomiasis *mansoni*. PUJ 15, 1:71-85.

Abou Hussien, N, Faheem, IM, Sweed, F, Ibrahim, A, 2022: Ultrastructural tegumental changes of *Trichinella spiralis* adult and larval stages after *in vitro* exposure to *Allium sativum*. Exp. Parasitol. 239, 10: 8314-9.

Akiho, H, Ihara, E, Motomura, Y, Nakamura, K, 2011: Cytokine-induced alterations of gastrointestinal motility in gastrointestinal disorders. World J. Gastrointest. Pathophysiol. 2:72-81. Alossaimi, MA, Alzeer, MA, Abdel Bar, F M, El-Naggar, MH, 2022: *Pelargonium sidoides* root extract: Simultaneous HPLC separation, determination, and validation of selected biomolecules and evaluation of SARS-CoV-2 inhibitory activity. Pharmaceuticals 15:1184-96.

Amer, SE, El-Shazly, KA, El-Shazly, SA, 2006: Immunostimulating effects of pelargonium reinforme/sidoides extract (Kalobin<sup>®</sup>) on mice infected with *Prohemistomum vivax*. Egypt. J. Exp. Biol. (Zool.) 2:117-21.

Attia, RAH, Mahmoud, AE, Farrag, HMM, Makboul, R, Mohamed, ME, *et al*, 2015: Effect of myrrh and thyme on *Trichinella spiralis* enteral and parenteral phases with inducible nitric oxide expression in mice. Mem. Inst. Oswaldo Cruz 110:1035-41.

Bany, J, Zdanowska, D, Zdanowska, R, Skopinska-Rozewska, E, 2003: Effect of herbal remedy on the development of *Trichinella spiralis* infection in mice. Poland J. Vet. Sci. 6, 3:6-8.

Ben Fredj, N, Chaabane, A, Chadly, Z, Ben Fadhel, N, Boughattas, NA, *et al*, 2014: Albendazole-induced associated acute hepatitis and bicytopenia. Scand. J. Infect. Dis. 46:149-51.

Blum, LK, Mohanan, S, Fabre, MV, Yafawi, RE, Appleton, JA, 2013: Intestinal infection with *T. spiralis* induces distinct, regional immune responses. Vet. Parasitol. 194:101-5.

**Bruschi, F, Chiumiento, L, 2011:** *Trichinella* inflammatory myopathy: Host or parasite strate-gy? Parasit. Vectors 4:42-7.

Bruschi, F, Saviozzi, M, Piaggi, S, Malvaldi, G, Casini, A, 2003: Up-regulation of the 31 kDa dehydroascorbate reductase in the modified skeletal muscle cell (nurse ce-ll) during *Trichinella* spp. infection. Inter. J. Parasitol. 33:1035-42.

**Bruschi, F, Chiumiento, L, 2012:** Immunomodulation in trichinellosis: Does *Trichinella* really escape the host immune system? Endocr. Metab. Immun. Disord. Drug Targets 12:4-15.

**CDC**, **2016**: Trichinellosis Fact Sheet-Division of Parasitic Diseases. August 2012: Archived from the original on 2016-05-22.

**Chen, Y, Huang, B, Huang, S, Yu, X, Li, Y, et** *al*, **2013**: Co-infection with *Clonorchis sinensis* modulates murine host response against *Trichinella spiralis* infection. Parasitol. Res. 112:3167 -79.

Chiumiento, L, Bruschi, F, 2009: Enzymatic antioxidant systems in helminth parasites. Parasitol. Res. 105:593-603.

Chuchalin, AG, Berman, B, Lehmacher, W,

**2005:** Treatment of acute bronchitis in adults with a *Pelargonium sidoides* preparation (EPs 7630): A randomised, double blind, placebo-controlled trial. Explore (NY). 1, 6:437-45.

**Ding, J, Bai, X, Wang, X, Shi, H, Cai, X**, *et al*, **2017:** Immune cell responses and cytokine profile in the intestines of mice infected with *T. spiralis*. Front. Microbiol. 8: 2069-72.

**Dunn, IJ, Wright, KA, 1985:** Cell injury caused by *Trichinella spiralis* in the mucosal epithelium of B10A mice. J. Parasitol. 71, 6:757-66.

**Dyab, AK, Ahmed, M, Abdelazeem AG, 2019:** Prevalence and histopathology of *Trichinella spiralis* larvae of slaughtered pigs in Cairo Governorate, Egypt. J. Egypt. Soc. Parasitol. 49, 2: 439-42

Elgendy, DI, Othman, AA, Hasby Sad, MA, Soliman, NA, Mwafy, SE, 2020: Resveratrol reduces oxidative damage and inflammation in mice infected with *Trichinella spiralis*. J. Helminthol. 94:e140-6.

Gabrashanska, M, Petkova, S, Teodorova, SE, 2019: The antioxidant status in *Trichinella spiralis*-infected rats, improved by Selenium supplementation. Open J. Chem. 5, 1:001-8.

Hamed, AMR, Abdel-Shafi, IR, Elsayed, MD, Mahfoz, AM, Tawfeek, SE, *et al*, 2022: Investigation of the effect of curcumin on oxidative stress, local inflammatory response, COX-2 Expression, and microvessel density in *Trichinella Spiralis* induced enteritis, myositis and myocarditis in mice. Helminthologia 59, 1:18-36.

Ilic, N, Kosanovic, M, Gruden-Movsesijan, A, Glamoclija, S, Milosavljevic, S, *et al*, 2021: Harnessing immunomodulatory mechanisms of *Trichinella spiralis* to design novel nano-medical approaches for restoring self-tolerance in autoimmunity. Immunol. Lett. 238:57-67

**Issa, RM, El-Arousy, MH, Abd EI-Aal, AA, 1998:** Albendazole: A study of its effect on experimental *Trichinella spiralis* infection in rats. Egypt. J. Med. Sci. 19:281-90

Kayser, OQ, Kolodziej, H, Kiderlen, A, 2001: Immunomodulatory principles of *Pelargonium sidoides*. Phytother. Res.15, 2: 122-6

Kazemzadeh, H, Mohammad, F, Mohammad, F, 2014: Evaluating expression of oxidative stress genes in response to *Trichinells spiralis* infection. Indian J. Sci. Res. 5, 1:305-9.

Kolodziej, H, Kayser, O, Radtke, O, Kiderlen, A, Koch, E, 2003: Pharmacological profile of extracts of *Pelargonium sidoides* and their constituents. Phytomedicine 10, 4:18-24. Kuperman, DA, Huang, X, Nguyenvu, L, Holscher, C, Brombacher, F, *et al*, 2005: IL-4 receptor signaling in Clara cells is required for allergen-induced mucus production. J. Immunol. 175:3746-52.

Li, RH, Pei, YJ, Li, QC, Huo, J, Ding, Y, Yin, GR, 2012: Efficacy of the albendazole orally administered at different dosages against *Trichinella spiralis* encapsulated larvae in mice. Chin. J. Parasitol. Parasit. Dis. 30, 3:184-8.

Lowry, OH, Rosebrough, NJ, Farr, AL, Randall, RJ, 1951: Protein measurement with the Folin-phenol reagent. J. Biol. Chem.193, 1:265-75.

Marshman, E, Booth, CE, Potten, CS, 2002:

Intestinal epithelial stem cells. Bioessays 24:91-8.

Mido, S, Fath, EM, Farid, AS, Nonaka, N, Oku, Y, *et al*, 2012: *T. spiralis*: Infection changes serum paraoxonase-1 levels, lipid profile, and oxidative status in rats. Exp. Parasitol. 131, 2:190-204.

Mohammed, ES, Youseef, AG, Mubarak, AG, Mawas, AS, Khalifa, FA, *et al*, 2022: Epidemiological perspective associated with principal risk factors of *Trichinella spiralis* infection in pigs and humans in Egypt. Vet. World 6:1430-7

**Morsy, TA, Sallam, TA, Hawam, SM, 2022:** Trichinosis (trichinellosis) in man and animals with reference to Egypt: An overview. JESP 52, 3:431-42

Nada, S, Mohammad, SM, Moad, HS, El-Shafey, MA, Al-Ghandour, AMF, *et al*, 2018: Therapeutic effect of *Nigella sativa* and ivermectin versus albendazole on experimental trichinellosis in mice. J. Egypt. Soc. Parasitol. 48, 1:85-92.

Oray, M, Abu Samra, K, Ebrahimiadib, N, Meese, H, Foster, CS, 2016: Long-term side effects of glucocorticoids. Expert. Op-in. Drug Safety 15:457-65.

Othman, AA, Abou Rayia, DM, Ashour, DS, Saied EM, Zineldeen, DH, *et al*, 2016: Atorvastatin and metformin administration modulates experimental *Trichinella spiralis* infection. Parasitol. Inter. 65:105-12.

**Pozio, E, 1991:** Current status of food-borne parasitic zoonoses in the Mediterranean and Af-

rican regions. Southeast Asian J. Trop. Med. Publ. Hlth. 22:S85-7

**Rózycki, M, Korpysa-Dzirba, W, Bełcik, A, Pelec, T, Mazurek J,** *et al*, **2022:** Analy- sis of a trichinellosis outbreak in Poland aft-er consumption of sausage made of wild bo-ar meat. J. Clin. Med. 11, 3:485-92.

Serna, H, Porras, M, Vergara, P, 2006: Mast cell stabilizer ketotifen [4-(1-methyl-4-piperidylidene)-4h-benzo[4,5] cyclohepta [1,2-b] thiophen-10 (9H)-one fumarate] prevents mucosal mast cell hyperplasia and intestinal dysmotility in experimental *T. spira-lis* inflammation in rat. J. Pharmacol. Exp. Therapeu. 319, 3:1104-11.

Fischer, AH, Jacobson, KA, Rose, J, Zeller, R A, 2008: Cutting sections of paraffin-embedded tissues. CSH Proto. May 1;2008: pdb.prot4987. doi: 10.1101/pdb.prot4987.

Sharma, R, Thompson, PC, Hoberg, EP, et al, 2020: Hiding in plain sight: discovery and phylogeography of a cryptic species of *Trichinella* (Nematoda: Trichinellidae) in wolverine (*Gulo gulo*). Int. J. Parasitol. 50: 277-82.

**Sofronic-Milosavljevic, LJ, Radovic, I, II-ic, N, Majstorovic, I, Cvetkovic, J, et al, 2013:** Application of dendritic cells stimula-ted with *T. spiralis* excretory-secretory antigens alleviates experimental autoimmuno- encephalomyelitis. Med. Microbiol. Immun- ol. 202:239-49.

**Stolley, J M, Campbell, DJ, 2016:** A 33 D1<sup>+</sup> dendritic cell/autoreactive CD4<sup>+</sup> T cell circuit maintains IL-2-dependent regulatory T cells in the spleen. J. Immunol. 197:2635-45.

**Wakelin, D, Lloyd, M, 1976:** Immunity to primary andchallenge infections of *Trichinella spiralis* in mice: A re-examination of conventional parameters. Parasitology 72, 2:173-82.

Wink, DA, Hines, HB, Cheng, RY, 2010: Nitric oxide and redox mechanisms in immune response. J. Leukoc. Biol. 89:873-91.

Wojtkowiak-Giera, A, Wandurska-Now-ak, E, Michalak, M, Derda, M, Łopaciuch J, 2012: Trichinellosis in mice: effect of albendazole on the glutathione transferase in the intestines. Folia Parasitol. 59, 4:311-24.

Yadav, AK, Temjenmongla, 2012: Efficacy of *Lasia spinosa* leaf extract in treating mice infected with *Trichinella spiralis*. Parasitol. Res 110, 1:493-8.

#### Explanation of figures

Fig.1: Section in small intestine of negative control (GI) showed normal intestinal villi.

Fig.2: Section in the small intestine of +ve control (GII) showed many scattered T.S. worms in lumen and within villi (red arrows) with distorted villous pattern (shorter and broader)(blue arrows) and increased goblet cell population (yellow arrow) as well as moderate infiltration by mononuclear inflammatory cells (black arrow) (H&E stain, X100).

Fig. 3: Small intestinal section of Albendazole treated (GIII) of mice showed few T.S. worms (red arrow), nearly restorted villous pattern (blue arrows) and mild infiltration by mononuclear inflammatory cells (black arrow) (H&E stain, X100) Fig.4: Small intestinal section (GIV) treated by Kalobin showed partially shortened villi (blue arrows), regenerating goblet cells yellow arrows) as well as moderate infiltration by mononuclear inflammatory cells (black arrow) (H&E stain, X100)

Fig.5: Small intestinal section of Kalobin pretreated (GV) showed partially retorted (blue arrows) and partially distorted villous pattern (red arrow) as well as mild mononuclear inflammatory cells.

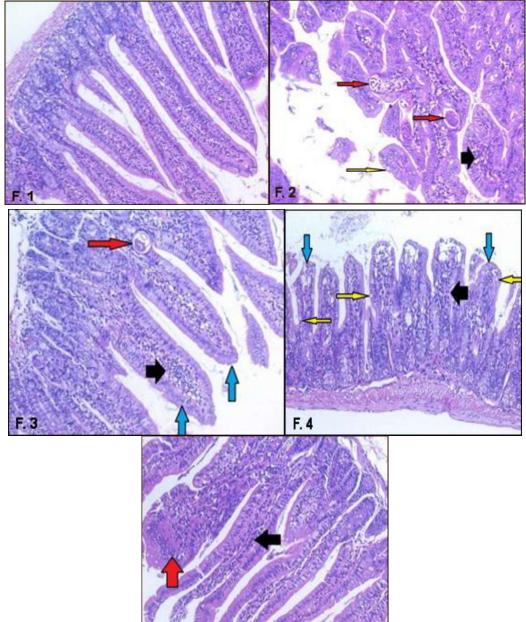

F. 5